

# **DECLARATION OF HEALTH – KARAKA 2022**

Lot	768	Colour	Вау	
Sex	Colt	Use	Thoroughbred	
Sire	Belardo	Dam	Champagne Walk	
Microchip No.	985125000119395	Year of Birth	2020	
Height:	15-32 LL	Weight:	4.86 hg	
Veterinary Surgeon	Dr Mark Chitty, BVSc			

1	Was the horse born and raised at Haunui Farm? If NO, please provide details below.		No No		
2	During the last 12 months, has the horse suffered from any form of colic or other intestinal/digestive disorder, or undergone any abdominal surgery? Is there any external evidence of previous abdominal surgery? If YES, please give full details below.		No		
3	During the last 12 months, has the horse suffered from any other illness or disease? If YES, please give full details below.	Yes	No No		
4	During the last 12 months, has the horse suffered from any accident, lameness, fracture, tendon or ligament injury. If YES, please give full details below.	Yes	No		
5	During the last 12 months, has there been any evidence of contagious or infectious disease in the location where the horse is kept? <i>If YES, please give full details below.</i>	Yes	No		
6	Has the above horse ever suffered from melanomas, sarcoids, warts or any other type of growth? If YES, please give full details below.	Yes	No		
7	If the horse is a colt, is there evidence of two testicles? If NO, please explain below.	Yes	No		
8	Does this horse have a parrot mouth?	Yes	No		
9	Does this horse have a club foot/feet? If YES, please explain below.	Yes	No		
10	To the best of your knowledge is the horse in good health and does the horse exhibit normal clinical signs? If NO, please give full details below	Yes	No No		
Further information in respect of questions 2-10. COLT HAD SURGERY RIGHT HANS FETLOCK -SURGICAL REPORT IN REPOSITORY COLT IS A RIG					
Other Comments;					

I hereby certify that to the best of my knowledge and belief the above particulars are true and correct.

Signed	Millin's Ne.	Print Name	MARU CHITY
	Dr Mark Chitty, BVSc		
Date	23/2/22		

113 Kidd Road, Karaka RD1 Papakura 2580, Auckland, New Zealand т +64 9 292 7154

haunuifarm.co.nz



Date: 1-10-21

Patient: Champagne Walk 20

Owner: Haunui Farm LP

## Diagnosis: Right hind fetlock sagittal ridge fragment

#### Surgery

The horse was placed in dorsal recumbency under general anesthesia on 30-9-21. The right hind fetlock was operated via dorsomedial and dorsolateral portals. The sagittal ridge fragment measured approximately 15mm by 10mm. It was removed with ronguers from the proximal joint. The bed of the fragment was healthy bone with some cartilage regrowth present. The joint appeared healthy with no score lines.

The incisions were closed with 0 Ethilon and bandages were applied.

The horse recovered without event.

### Dorsal fragment before and after removal

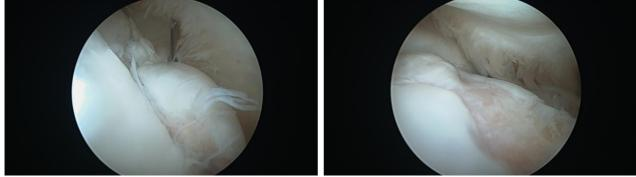

**Healthy condyles** 

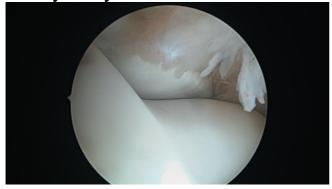

#### Treatments

The horse received intravenous and intramuscular antibiotics for 24 hours while at the hospital. The bandages were changed 2 days following surgery and the sutures appeared normal.

Clinic: 12 Sim Road, Karaka. Postal: PO Box 135 Drury 2247 Phone Karaka: +64 9 294 7307 Phone Kumeu: +64 9 412 7388
<u>vets@vetassociates.co.nz</u>
Ivan Bridge Director Emeritus, BVSc Neil Houston Director, BVSc, MACVSc (EqMed)
Lacy Kamm Director, DVM, MS, DACVS Jenny Sonis Director, DVM, MS,
DACVIM
Kevin Miers Director Emeritus, BVSc Jeremy Bullock Director, BVSc (Dist), BSc Felicity Wade Director, BVSc Alex Fowler BVSc, DACVS-LA
Ben Vosloo BVSc Jordana Del La Varis BVSc (Dist) Kaylin Touché DVM Ella Chappaz BVSc



#### Treatments at home

**Phenylbutasone**- Give 1 syringe by mouth daily beginning the day following dismissal from the hospital. Give for 3 days.

**Bandages-** The bandage will need to be changed every 4-5 days until the sutures are removed. This horse kicks during bandage changes and should be sedated heavily. **Sutures-** The sutures should be removed in 2 weeks.

#### Rehabilitation

The horse will need 3 weeks in a box. After the sutures are removed allow turn out for 1 week in a small pen (no larger than 20m by 20m). After 3 weeks post-op, allow normal turn out.

#### Prognosis

Excellent.

If you have any questions or concerns, please call us at the clinic, 09 294 7307.

ann

Lacy Kamm DVM, MS, DACVS